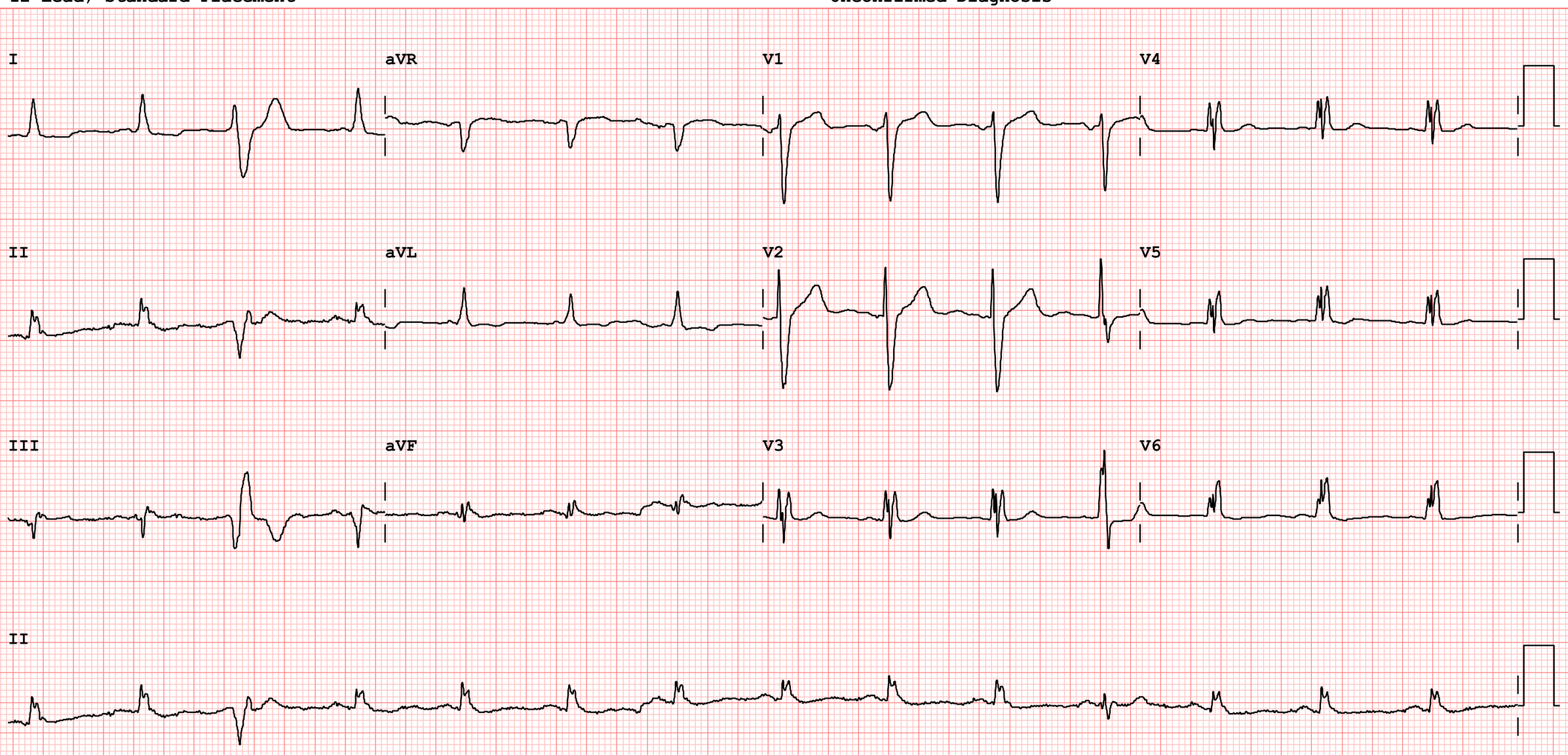
PULUMATI RAVINDAR 23/11/2022 16:54:41

60 Years Male SRINIVASA HEART CENTRE,HNK,WGL.

Rate	84	. SINUS RHYTHM	.....normal P axis, V-rate 50- 99
RR	714	. VENTRICULAR PREMATURE COMPLEX	.....V complex w/ short R-R interval
PR	132	. BORDERLINE INTRAVENTRICULAR CONDUCTION DELAY	.....QRSd >112mS
QRSD	114	. NONSPECIFIC T ABNORMALITIES, LATERAL LEADS	.....T <-0.10mV, I aVL V5 V6
QT	352		
QTcB	417		
QTcF	394		
--AXIS--			
P	62		
QRS	14		
T	163		

- ABNORMAL ECG -

12 Lead; Standard Placement Unconfirmed Diagnosis



Device: Speed: 25 mm/sec Limb: 10 mm/mV Chest: 10.0 mm/mV F 60~ 0.15-150 Hz 100B CL P?